Science Question 3: Susceptibility of Mice to Gastrointestinal Toxicity

Chad Thompson, Ph.D.
ToxStrategies, Inc.
Supported by ACC
June 25, 2014

Tox Strategies



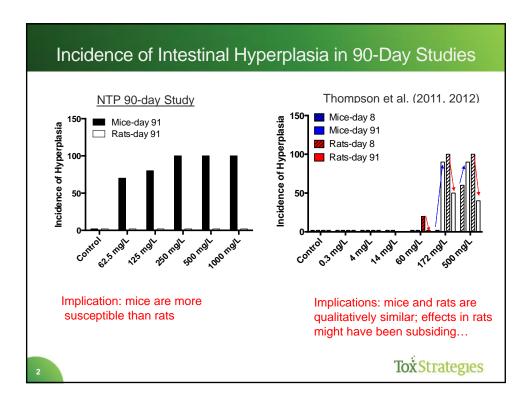

90-Day Rat Study Report Concluded: Southern Research: "The microscopic lesions...were consistent with the type of non-neoplastic lesions that were observed in previous studies in... rats (histiocytic cellular infiltration) or mice (histiocytic cellular infiltration, diffuse epithelial hyperplasia) for 2 years...In the current rat study, the intestinal lesions were more similar to lesions observed in the previous mouse study than to the previous rat study. The reason for this discrepancy...is unknown." Blunting & thickening of villi Histocytic cells in lamina propria of villus tips NTP (2007) ■ MOA (2012) Elongation of crypts vater (mL/day) (regenerative hyperplasia) Rat 170 mg/L **Tox**Strategies

